

## Coincidence of primary adrenocortical carcinoma and melanoma

Ko, Ye Lynn; Kumar, Vaishnavi; Lippert, Juliane; Diaz-Cano, Salvador; Skordilis, Kassiani; Kimpel, Otilia; Kircher, Stefan; Asia, Miriam; Elhassan, Yasir; Altieri, Barbara; Ronchi, Cristina

DOI:

[10.1186/s12902-022-01253-7](https://doi.org/10.1186/s12902-022-01253-7)

License:

Creative Commons: Attribution (CC BY)

*Document Version*

Publisher's PDF, also known as Version of record

*Citation for published version (Harvard):*

Ko, YL, Kumar, V, Lippert, J, Diaz-Cano, S, Skordilis, K, Kimpel, O, Kircher, S, Asia, M, Elhassan, Y, Altieri, B & Ronchi, C 2023, 'Coincidence of primary adrenocortical carcinoma and melanoma: three CASE reports', *BMC Endocrine Disorders*, vol. 23, 4. <https://doi.org/10.1186/s12902-022-01253-7>

[Link to publication on Research at Birmingham portal](#)

### General rights

Unless a licence is specified above, all rights (including copyright and moral rights) in this document are retained by the authors and/or the copyright holders. The express permission of the copyright holder must be obtained for any use of this material other than for purposes permitted by law.

- Users may freely distribute the URL that is used to identify this publication.
- Users may download and/or print one copy of the publication from the University of Birmingham research portal for the purpose of private study or non-commercial research.
- User may use extracts from the document in line with the concept of 'fair dealing' under the Copyright, Designs and Patents Act 1988 (?)
- Users may not further distribute the material nor use it for the purposes of commercial gain.

Where a licence is displayed above, please note the terms and conditions of the licence govern your use of this document.

When citing, please reference the published version.

### Take down policy

While the University of Birmingham exercises care and attention in making items available there are rare occasions when an item has been uploaded in error or has been deemed to be commercially or otherwise sensitive.


If you believe that this is the case for this document, please contact [UBIRA@lists.bham.ac.uk](mailto:UBIRA@lists.bham.ac.uk) providing details and we will remove access to the work immediately and investigate.

CASE REPORT

Open Access



# Coincidence of primary adrenocortical carcinoma and melanoma: three CASE reports

Ye Lynn Ko<sup>1</sup>, Vaishnavi Kumar<sup>1^</sup>, Juliane Lippert<sup>2</sup>, Salvador Diaz-Cano<sup>3</sup>, Kassiani Skordilis<sup>3</sup>, Otilia Kimpel<sup>2</sup>, Stefan Kircher<sup>4</sup>, Miriam Asia<sup>1</sup>, Yasir S. Elhassan<sup>5,6</sup>, Barbara Altieri<sup>2</sup> and Cristina L. Ronchi<sup>2,5,6\*</sup> 

## Abstract

**Background** Adrenocortical carcinoma (ACC) is a rare endocrine malignancy with a heterogeneous prognosis, while adrenal metastasis from other primary cancers, including melanoma, may occur more frequently. ACC may rarely occur as part of familial cancer syndromes, but even in sporadic cases, a significant proportion of patients had other malignancies before or after diagnosis of ACC. Herein we present three cases where sporadic ACC was identified in patients with coexistent or previous history of melanoma.

**Case description** Patient 1 - A 37-yr-old man with a superficial spreading *BRAF*-positive melanoma was found to harbour a progressively growing left adrenal mass. Initially, he was suspected of having adrenal metastasis, but the histology after adrenalectomy confirmed ACC. Patient 2 - A 68-year-old man with a history of recurrent *BRAF*-positive melanoma was diagnosed with disseminated metastatic melanoma recurrence, including a rapidly enlarging left adrenal mass. Consequently, he underwent left adrenalectomy, and histology again confirmed ACC. Patient 3 - A 50-yr-old man was referred with histological diagnosis of metastatic ACC. He had a background history of pT1 melanoma.

We undertook targeted sequencing of ACC tissue samples in all cases. Somatic variants were observed in the known driver genes *CTNNB1* (Patient 1), *APC* and *KMT2D* (Patient 2), and *APC* and *TP53* (Patient 3). Germline *TP53* variants (Li-Fraumeni syndrome) were excluded in all cases.

Retrospective review of our patient cohort in the last 21 years revealed a frequency of 0.5% of histologically diagnosed melanoma metastasis among patients referred for adrenal masses. On the other hand, 1.6% of patients with histologically confirmed ACC had a previous history of melanoma.

**Conclusion** Sporadic ACC can occur in the background of melanoma, even if adrenal metastasis might appear to be the most likely diagnosis. Coexistent primary adrenal malignancy should be considered and investigated for in all patients with a history of melanoma with suspicious adrenal lesions.

**Keywords** Adrenal gland, Adrenocortical cancer, Melanoma, Differential diagnosis

<sup>^</sup>Vaishnavi Kumar is deceased.

\*Correspondence:

Cristina L. Ronchi  
C.L.Ronchi@bham.ac.uk

<sup>1</sup> Department of Endocrinology, Queen Elizabeth Hospital, University Hospitals Birmingham NHS Foundation Trust, Birmingham, UK

<sup>2</sup> Division of Endocrinology and Diabetes, Department of Internal Medicine I, University Hospital, University of Würzburg, Würzburg, Germany

<sup>3</sup> Department of Histopathology, University Hospitals Birmingham NHS Foundation Trust, Birmingham, UK

<sup>4</sup> Institute for Pathology, University of Würzburg, Würzburg, Germany

<sup>5</sup> Institute of Metabolism and System Research, College of Medical and Dental Sciences, University of Birmingham, Edgbaston B15 2TT, UK

<sup>6</sup> Centre for Endocrinology, Diabetes, and Metabolism (CEDAM), Birmingham Health Partners, Birmingham, UK



© The Author(s) 2023. **Open Access** This article is licensed under a Creative Commons Attribution 4.0 International License, which permits use, sharing, adaptation, distribution and reproduction in any medium or format, as long as you give appropriate credit to the original author(s) and the source, provide a link to the Creative Commons licence, and indicate if changes were made. The images or other third party material in this article are included in the article's Creative Commons licence, unless indicated otherwise in a credit line to the material. If material is not included in the article's Creative Commons licence and your intended use is not permitted by statutory regulation or exceeds the permitted use, you will need to obtain permission directly from the copyright holder. To view a copy of this licence, visit <http://creativecommons.org/licenses/by/4.0/>. The Creative Commons Public Domain Dedication waiver (<http://creativecommons.org/publicdomain/zero/1.0/>) applies to the data made available in this article, unless otherwise stated in a credit line to the data.

## Background

Adrenocortical carcinoma (ACC) is a rare and aggressive endocrine malignancy with an incidence of 0.7–2.0 cases/million/year. It commonly arises sporadically, but in rare cases, may also be a part of familial syndromes [1, 2]. ACC has been traditionally linked to Li-Fraumeni syndrome (LFS), an autosomal dominant disorder, caused by germline variants in the suppressor gene *TP53*, where co-tumours, such as leukemia, sarcomas, brain tumours, and breast cancers, are often seen [3, 4]. Overall, ACC develops in 6–13% of individuals with LFS [5]. ACC can occur in the context of other hereditary genetic syndromes such as Beckwith-Wiedemann syndrome, Von Hippel-Lindau disease, multiple endocrine neoplasias (types 1 and 2), Carney complex, Lynch syndrome, or hereditary non-polyposis colorectal cancer and familial adenomatous polyposis [6–9]. Even outside recognised familial cancer syndromes, sporadic ACC can arise synchronously with or in the background of other malignant tumours, such as testicular and ovarian tumours, rectal cancer, stomach gastrointestinal stromal tumour, osteosarcoma, rhabdomyosarcoma, myoepithelioma, and neuroblastoma [10–13]. However, to our knowledge, coexistence or direct association between ACC and melanoma has never been reported.

Melanoma is the most aggressive type of skin cancer, arising from the pigment-producing cells melanocytes. The adrenal gland is one of the most common sites of metastasis after the lung, liver, and bone [14]. Most cases of melanoma are sporadic while the most frequent somatic mutation occurs in the 600th codon of the gene *BRAF* (50% of cases) [15]. Oncogenic RAS genes (*NRAS*, *HRAS*, and *KRAS*) are also recurrently mutated (30% of The Cancer Genome Atlas cases) [16]. Loss-of-function mutations can also affect tumor suppressor genes, such as *NF1*, *TP53*, and *CDKN2A*, mutually exclusive to *BRAF*.

The genetic background of ACC is mainly heterogeneous. The most common alterations involve the activation of the Wnt/ $\beta$ -catenin pathway (i.e., variants in *ZNRF3*, *CTNNB1*, and *APC*) or the p53 apoptosis/Rb1 cell cycle (i.e., variants in *TP53* and *CDKN2A*) [17–20]. Additionally, loss of heterozygosity at the 11p15 locus, leading to loss of maternal imprinting and increased expression of IGF2, is observed in up to 85% of adult ACC [19, 21, 22]. More rarely, alterations in chromatin remodelling/maintenance and PKA/cAMP signalling have also been reported [23, 24].

Herein, we present three cases where ACC was identified in patients with a history of melanoma, from two European Centres. For all cases, targeted sequencing of ACC tissue was undertaken. We also retrospectively

studied the case records of patients assessed at a large tertiary adrenal tumour service in the UK in a 21 year period (2000–2021) to further evaluate the coexistence of ACC and melanoma. This presented an opportunity to reflect on the differential diagnosis of malignant adrenal lesions, particularly in the context of cancer that can metastasise to the adrenal gland.

## Case presentation

Demographic, clinical, histopathological, and hormonal data of the presented cases are reported in Table 1. Representative haematoxylin-eosin staining samples of the ACC are shown in Fig. 2.

Case 1: A 37-year-old man seen by Dermatology for a superficial spreading, *BRAF*-positive malignant melanoma on his right flank diagnosed in May 2019. His mother developed breast cancer at the age of 30 years and his brother developed lung cancer aged 48. He underwent an excisional biopsy of the skin lesion, and the histology was consistent with tumour stage pT3b, sentinel lymph node-negative, and positive somatic *BRAF* pathogenic variant (c.1799T>A, p.Val600Glu). He underwent a Thorax-Abdomen-Pelvis (TAP) CT scan in November 2019, which detected a 6 cm left adrenal mass and multiple small lung nodules. A subsequent Positron Emission Tomography CT (PET-CT) showed avid FDG uptake in the adrenal lesion, but not in the lung nodules. Surveillance TAP CT scans showed a significant increase in the size of the adrenal lesion to 7.2 cm over 6 months, which was therefore considered suspicious for adrenal metastasis (Fig. 1 – Case 1). The tiny lung nodules remained stable. He was referred to our Adrenal Multi-Disciplinary Team (MDT) meeting for further investigations. To differentiate between adrenal metastasis and primary ACC, we performed a complete adrenal workup, including overnight dexamethasone suppression test, adrenal androgens, and plasma metanephrines and normetanephrines, which did not show any adrenal hormonal excess (Table 1).

The patient underwent left adrenalectomy, for a presumed oligometastasis from melanoma, in May 2020. Histology revealed a microscopic appearance and molecular and immunohistochemical profiles completely different from a malignant melanoma. Instead, light microscopy appearances and electron microscopy findings were compatible with a primary adrenocortical origin tumour. The tumour showed patchy synaptophysin and diffuse NSE expression but was negative for all applied melanoma markers (melan-A, Fig. 2 – Case 1, S-100, HMB-45, SOX10) and other adrenocortical markers (inhibin, calretinin). Slides were imaged with the Leica Aperio Versa brightfield scanning microscope

**Table 1** Demographic, clinical data and hormonal tests at the time of diagnosis of adrenocortical carcinoma

Characteristic	Case 1	Case 2	Case 3
Sex/Age (yrs)	M/37	M/68	M/50
<b>Biochemistry at diagnosis</b>			
Sodium - mmol/L (nr)	142 (133–146)	137 (133–146)	138 (133–146)
Potassium - mmol/L (nr)	4.2 (3.5–5.3)	4.6 (3.5–5.3)	5.0 (3.5–5.3)
Creatinine - $\mu$ mol/L (nr)	91 (64–104)	85 (64–104)	76 (0–117)
eGFR - mL/min (nr)	82 (> 60)	78 (> 60)	107 (> 60)
<b>Endocrine workup at diagnosis</b>			
Aldosterone - pmol/L (nr)	286 (< 750)	NA	NA
Renin - mU/L (nr)	35.1 (4.2–59.7 supine)	NA	NA
Cortisol post 1 mg dexamethasone - mmol/L (nr)	< 28 (< 50)	NA	NA
ACTH - ng/L (nr)	27.5 (0–46)	NA	NA
Androstenedione - nmol/L (nr)	5.8 (1.1–5.6)	1.6 (1.1–5.6)	NA
Testosterone - nmol/L (nr)	23.1 (7.0–27.0)	18.9 (7.0–27.0)	NA
DHEAS - $\mu$ mol/L (nr)	10.88 (3.80–13.10)	NA	NA
17OHP - nmol/L (nr)	2.5 (1.2–3.7)	3.1 (1.2–3.7)	NA
Plasma or urinary metanephrines	Normal	NA	NA
<b>Family history</b>			
	Mother breast cancer Brother lung cancer	Negative	One brother melanoma One brother testis cancer
<b>Histology of melanoma</b>			
Initial staging	pT3b	metastatic	pT1a
BRAF status	c.1799T>A, p.V600E	c.1799T>A, p.V600E	Unknown
<b>Histology of ACC</b>			
Initial staging	pT2 dedifferentiated	pT3 L1 V1 N0 blastematosus	pT3 M1
ENSAT tumour stage	2	3	4
Weiss score	4	unknown	9
Ki67 index	11%	80%	50%

eGFR estimated glomerular filtration rate; ACTH adrenocorticotrophic hormone; DHEAS dehydroepiandrosterone sulphate; 17OHP 17 hydroxyprogesterone; NA not available, nr normal range

(Leica Biosystems, Wetzlar, Germany) and pictures were obtained using the Aperio ImageScope software (Leica Biosystems) (Fig. 2a). The tumour did not express SMA, desmin, CD31, CD34, CD17, or chromogranin. There was no loss of SNF5. It was concluded that this was a de-differentiated ACC (pT2) with Weiss score 4, modified Weiss score 5, Ki-67 index 10–11%, completely resected (R0).

Case 2: A 68-year-old man with a history of recurrent melanoma and three previous resections in 2001 (right lower back) and April 2013 (right upper back and right upper abdomen), presented in March 2019 with suspected disease recurrence in the right axilla and subcutaneous nodules in the thoracic region. Genetic investigations were not previously performed to investigate the presence of somatic *BRAF* variants. There was no family history of cancer. Biopsy confirmed metastatic melanoma positive for a pathogenic variant in codon 600 of the *BRAF* gene (c.1799T>A, p.Val600Glu). A staging

TAP CT scan revealed disseminated metastatic disease with multiple subcutaneous, mediastinal and peritoneal nodules, indeterminate liver deposits and bilateral adrenal lesions.

The patient was commenced on a combination of Nivolumab and Ipilimumab in August 2019. His metastatic melanoma showed an excellent response to immunotherapy with disappearance of the nodal and right adrenal disease manifestation, apart from the left adrenal mass which increased in size from 19 mm to 62 mm on serial surveillance imaging (Fig. 1 – Case 2). Following this rapid increase in size of the presumed left adrenal metastasis, which was inconsistent with the response to immunotherapy in the rest of the body, a decision was made to proceed with left adrenalectomy (December 2020).

The histology of the resected adrenal mass did not show any features consistent with melanoma but rather showed an ACC (pT3 L1 V1 N0) with high histological

**Case 1**

A)



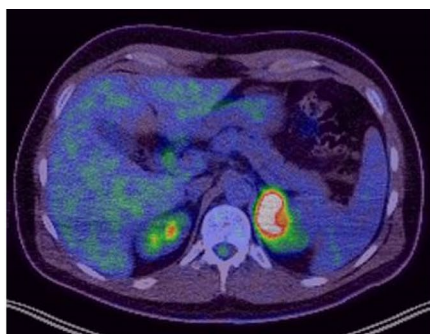

B)

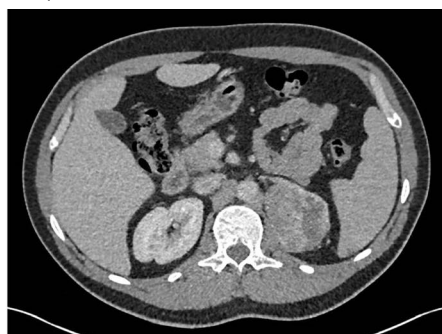

**Case 2**

A)



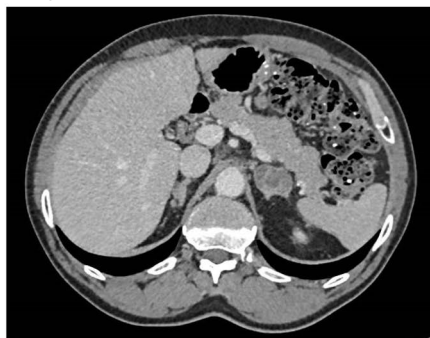

B)

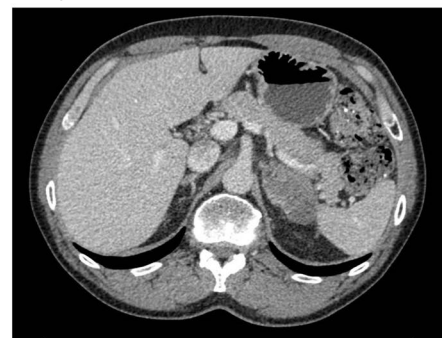

**Case 3**

A)



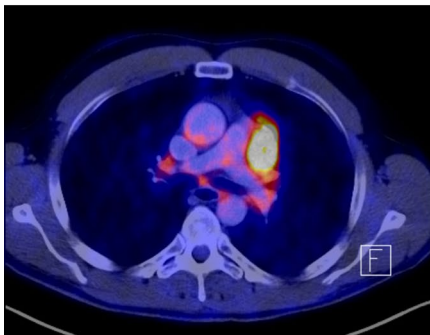

B)



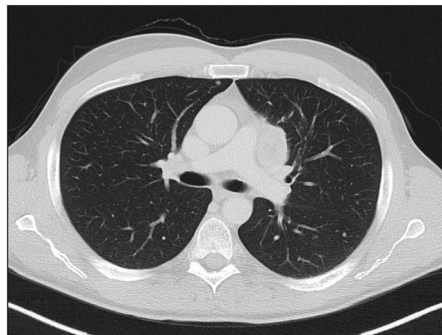

**Fig. 1** Radiological imaging of large adrenocortical lesions before surgery or at the time of disease recurrence. Case 1 (at time of diagnosis). Panel **a**) FDG-PET CT scan December 2019: The left adrenal mass is concordant with the CT scan from November. The lesion shows abnormal FDG uptake with maximum SUV is 16.2. The lesion remains highly suspicious of soft tissue metastasis from melanoma. Panel **b**) Abdomen Pelvis CT scan April 2020: The left adrenal mass measures up to 73 mm maximum axial dimension. It is closely related to the medial aspect of the spleen where direct invasion cannot be excluded, to the left crus of the left kidney but there are thought to be thin planes of separation from these structures. No evidence of other metastatic disease. Case 2 (at time of diagnosis). Panel **a**) and Panel **b**) Thorax Abdomen Pelvis CT scan October 2020 – Panel **b**) (compared to July 2020 – Panel **a**): Further enlargement of the isolated multicystic left adrenal metastasis, now 62.0 mm x 32.5 mm (compared to 33 x 26 mm in 3 months' interval). The metastasis now abuts the stomach and spleen as well as the pancreas. Multi-planar reconstruction suggests the stomach rugae are lying against the metastasis rather than being invaded by it. No evidence of other metastatic disease. Case 3 (at time of disease recurrence). Panel **a**) FDG-PET CT scan and **b**) Abdomen Pelvis CT scan March 2015 at time of tumor progression. Evidence of lung metastases and new lymph nodes metastasis in the mediastinum

grade and blastematos characteristics (Fig. 2- Case 2). The tumour cells revealed focal cytoplasmic expression of calretinin and synaptophysin, and they were negative for S100, HMB45, melan A, and chromogranin. The Ki-67 index was 80% with incomplete resection status (R1). The shown microscopy images were acquired using the ZEN core software (version 3.1). The minimal resolution was 1.375 µm for 4x magnification, 0.61 for 10x, 0.37 for 20x, and 0.29 for 40x (Fig. 2b).

Case 3: A 50-year-old man came to our attention 1 month after the radical surgical resection of a right ACC associated with single liver metastasis (ENSAT stage IV). He presented a few months earlier with an incidental retroperitoneal lesion, infiltrating the liver, and dyspnoea. Urinary normetanephrine and metanephrine were within the normal range but no other hormonal diagnostic workup was performed before adrenalectomy. Histology reported described a 225 mm necrotic adrenal lesion with infiltration of the liver segment VIII and 25 mm single liver metastasis within segment VIII/IV (Fig. 2 - Case 3). Immunohistochemistry for SF1, inhibin, and melan A was positive and was therefore consistent with ACC (pT3, M1), Weiss score of 9 and Ki-67 index of 50%. The shown H&E slides were imaged with the Leica Aperio Versa brightfield scanning microscope (Leica Biosystems, Wetzlar, Germany) and picture were obtained using the Aperio ImageScope software (Leica Biosystems) (Fig. 2c).

The patient reported that he underwent a resection of a 0.72 mm melanoma of the left shoulder (pT1a, N0, M0) 11 years earlier. His brother also suffered from melanoma and another brother had a history of testicular cancer.

### Treatment and follow-up

Case 1: The patient was commenced on adjuvant mitotane therapy in June 2020 in line with the local and international guidelines [25]. His surveillance imaging up to December 2021 did not show any local recurrence or distant metastasis. The known small indeterminate lung nodules have remained stable over time. The local

Dermatology team is simultaneously following him to monitor the melanoma.

Case 2: The patient was commenced on adjuvant mitotane therapy in January 2021 in line with the local and international guidelines [25]. However, mitotane had to be permanently discontinued due to significant hepatotoxicity. Oncologists continue to closely monitor his melanoma. Surveillance TAP CT scans until December 2021 showed no recurrence of his ACC and stable appearances of the right lower lobe subpleural nodule.

Case 3: Because of the high risk of recurrence, the patient was treated with 4 cycles of adjuvant carboplatin and etoposide [26]. After tumour progression with two lung metastases, etoposide-doxorubicin-platinum associated with mitotane were started [27], but unfortunately without any objective response. He was subsequently treated with 8 cycles of gemcitabine plus capecitabine [28] and radiotherapy to one metastasis in the mediastinum. In March 2015, FDG-PET/TC scan showed progression of the lung metastases and the development of a new lymph node metastasis in the mediastinum (Fig. 1 – Case 3). Mitotane therapy was discontinued, and he was commenced on streptozotocin chemotherapy. His disease remained stable and streptozotocin was continued for 21 cycles but then he developed new liver metastasis in segment II. In April 2016, the patient underwent resection of the liver metastasis and resection of thoracic metastases 1 month later. He remained tumour-free until December 2021.

### Genetic analysis

#### Genetic counselling

Due to two different types of malignancies, genetic counselling was recommended for patient 1 (additional family history for other cancer types) and 2. Genetic testing for *TP53* gene alterations (screening for Li-Fraumeni Syndrome) was performed and came back negative in both cases. Genetic counselling was not undertaken for Case 3.

(See figure on next page.)

**Fig. 2** Representative histological pictures – Immunohistochemistry patterns of the three adrenocortical carcinomas. Case 1. Adrenocortical carcinoma composed of trabeculae and cords of medium cells with eosinophilic cytoplasm dispersed within myxoid stroma (panel A, H&E, 5x). The tumour was negative to Melan A (panel B, Melan A, 10x). Slides were imaged with the Leica Aperio Versa brightfield scanning microscope (Leica Biosystems, Wetzlar, Germany) and pictures were obtained using the Aperio ImageScope software (Leica Biosystems). Scale bar = 200 µm and 10 µm, respectively. Case 2. Adrenocortical carcinoma with blastematos histological features. The neoplasm revealed extra-adrenal extension, venous vascular invasion (panel A, H&E 12.5x), high nuclear/cytoplasmic ratio with confluent necrosis (panel B, H&E, 100x), frequent mitotic figures (panel C, H&E 200x), and numerous atypical mitoses (panel D, H&E 400x). The images were acquired using the ZEN core software (version 3.1). The minimal resolution was 1.375 µm for 4x magnification, 0.61 for 10x, 0.37 for 20x, and 0.29 for 40x. Scale bar = 2 mm, 200 µm, 100 µm and 50 µm, respectively. Case 3. Adrenocortical carcinoma with infiltration of the liver. The microscopic report described a diffuse tumour architecture with necrosis, tumour cells with a high nuclear grade, mitotic count of > 20 mitoses/50 HPF, atypical mitotic figure, sinusoidal, vascular, and capsular invasion. H&E slides were imaged with the Leica Aperio Versa brightfield scanning microscope (Leica Biosystems, Wetzlar, Germany) and picture were obtained using the Aperio ImageScope software (Leica Biosystems) with 10x (panel A) and 20x (panel B) enlargement. Scale bar = 200 µm. All the images have been acquired without filters, additional processing, or adjustment for size or color

Case 1



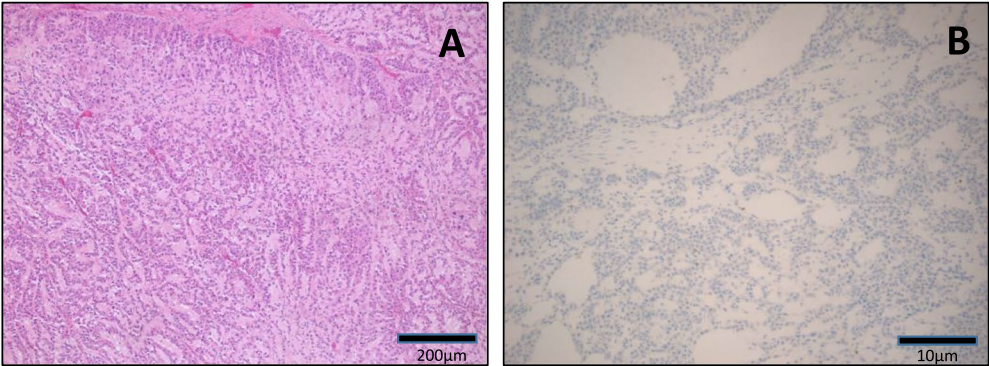

Case 2



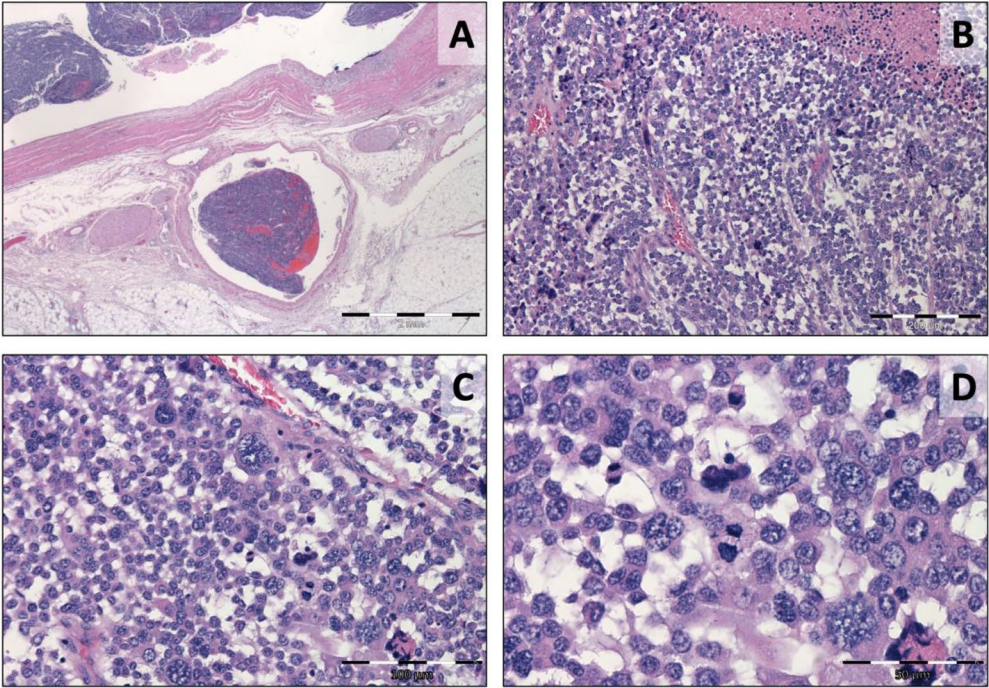

Case 3

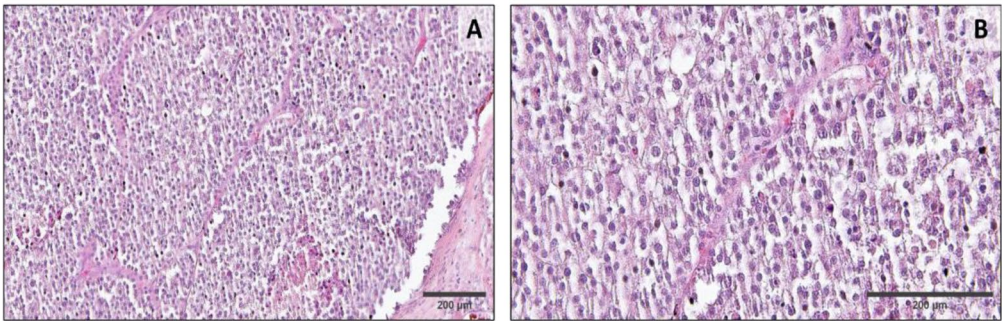

Fig. 2 (See legend on previous page.)

### Targeted next-generation sequencing (NGS)

Targeted DNA sequencing was undertaken on the three tumour samples as part of a previous study (Case 3, [20] or an ongoing collaborative project (Case 1 and 2, data unpublished). FFPE ACC tumour material and EDTA blood samples were collected to investigate somatic variants by targeted next-generation sequencing (NGS). Tumour-DNA and leukocyte were isolated using commercially available kits (GeneRead DNA FFPE Kit, Qiagen, Hilden, Germany, and NucleoSpin Blood L Kit (Macherey-Nagel, Bethlehem, PA), respectively. Samples were either enriched with a Cell3 Target Custom Panel (Nonacus, Birmingham, United Kingdom) – including 33 genes known to be associated with ACC (gene list provided in Suppl Table 1) – (Case 1 and 2) or with the Human Comprehensive Cancer Panel (Qiagen) – including a total of 160 cancer-related genes (Case 3) [20]. Sequencing was performed on a NextSeq500 with Mid Output Reagent Kit V2 and 150 cycles paired-end read sequencing or on a MiSeq with 300 cycles paired-end sequencing (Illumina Inc., San Diego, CA, USA), respectively. Raw data were aligned and analysed with

GensearchNGS (Phenosystems S.A., Belgium). For detection of single nucleotide variants (SNV) and small insertions and deletions (small Indels) the called variants were filtered as followed: exon distance <21; variant allele frequency (VAF) >0.1; Minor Allele Frequency (MAF) <0.02; variant balance >0; Type=worse than synonymous [20]. By comparing data from tumour and blood samples, variants were classified as somatic (detectable only in tumour sample) or germline (detectable in tumour and blood sample).

### Results

A detailed summary of all the observed variants is shown in Table 2.

Case 1: a somatic variant was found in a known disease-causing hot-spot region of gene *CTNNB1* (NM\_001904.3, c.133C>T, p. Ser45Pro), leading to constitutively activated  $\beta$ -Catenin. No germline variants in any of the 33 genes analysed by targeted NGS were detected.

Case 2: we observed two likely oncogenic somatic variants, one in *APC* (NM\_000038.5, c. 14C>T, p.Ser5Leu)

**Table 2** Results of targeted sequencing analysis in the three patients with adrenocortical carcinoma and a previous history of melanoma

	Type of gene panel	Variant (gene name and position)	Amino acid substitution	classification
Case 1	33 genes <sup>a</sup>	<b>Somatic:</b> <i>CTNNB1</i> : NM_001904.3: c.133C>T	p. Ser45Pro	likely oncogenic
Case 2	33 genes <sup>a</sup>	<b>Germline: -</b> <b>Somatic:</b> <i>APC</i> : NM_000038.5, c. 14C>T <i>KMT2D</i> : NM_003482.3, c.12935C>T	p.Ser5Leu p.Ser4312Phe	likely oncogenic likely oncogenic
		<b>Germline:</b> <i>MLH1</i> : NM_000249.3: c.977T>C <i>ATM</i> : NM_000051.3: c.2119T>C	p.Val326Ala p.Ser707Pro	uncertain likely benign
Case 3	160 genes <sup>b</sup>	<b>Somatic:</b> <i>APC</i> : NM_001127511, c.G4558T <i>TP53</i> : NM_000546.5, c.365_366del	p.E1520X p.Val122Aspfs <sup>a</sup> 26	likely oncogenic likely oncogenic
		<b>Germline:</b> <i>AKT2</i> : NM_001626.5:c.177A>G <i>ATM</i> : NM_000051.3:c.7316T>C <i>CBLB</i> : NM_170662.4:c.2581G>T <i>CBLB</i> : NM_170662.4:c.1865G>C <i>FANCD2</i> NM_001018115.2:c.78A>C <i>FANCD2</i> : NM_001018115.2:c.2141C>T <i>NOTCH2</i> : NM_024408.3:c.3980A>G <i>PMS2</i> : NM_000535.6:c.1621A>G	p.Glu59= p.Val2439Ala p.Asp861Tyr p.Ser622Thr p.Gln26His p.Pro714Leu p.Asp1327Gly p.Lys541Glu	likely benign uncertain uncertain likely benign likely benign benign benign benign

Somatic variants detected in formalin-fixed paraffin-embedded tissue material from adrenocortical carcinoma

<sup>a</sup> Customised gene panel including 33 ACC-specific genes (see Suppl Table 1)

<sup>b</sup> Commercially available gene panel including 160 cancer-related genes

and one in *KMT2D* (NM\_003482.3, c.12935C>T, p.Ser4312Phe). In addition, the targeted sequencing of DNA isolated from whole blood revealed germline variants in genes *MLH1* (NM\_000249.3, c.977T>C, p.Val326Ala) and *ATM* (NM\_000051.3, c.2119T>C, p.Ser707Pro), which were classified as a variant of uncertain significance and likely benign, respectively.

Case 3: two somatic variants were detected in *APC* (NM\_001127511, c.4558G>T, p.E1520X) and *TP53* (NM\_000546.5, c.365\_366del, p.Val122Aspfs\*26) both classified as likely oncogenic. Moreover, interestingly, in this case eight germline variants were observed in 6 different genes (out of 160 investigated), including *PMS2* (benign) and *ATM* (likely benign). Among these, only variants in gene *CBLB* was classified as of uncertain significance.

### Frequency of melanoma as second cancer in patients with ACC

We then retrospectively evaluated the cohort of patients with suspicious adrenal lesions presented at the Queen Elizabeth Hospital Birmingham between 2000 and 2021 to investigate the relevance of past medical history of melanoma. First, we looked at the frequency of history of melanoma, but without recognised familial cancer syndromes, in our cohort of patients with diagnosed ACC. We observed 2 out of 126 patients with a documented history of melanoma (1.6% of total). Second, we checked the frequency of diagnosed adrenal metastasis from primary melanoma among patients referred for indeterminate/suspicious adrenal masses. Altogether, only one out of 201 patients (0.5%) had a histological diagnosis of melanoma metastasis. This percentage was higher when considering only patients with a previous history of non-adrenal cancers (1 out of 48; 2%).

### Discussion and conclusion

We present three cases of ACC diagnosed in patients with a history of melanoma. In two cases, adrenalectomy was undertaken for a presumed oligometastasis from underlying malignant *BRAF*-mutated melanoma. However, histology of the adrenal lesions was consistent with primary adrenal cancer, and adjuvant treatment with mitotane was promptly started. In the third case, ACC occurred in a background history of low-aggressive melanoma.

The association of two primary malignancies could be approached from two perspectives. First, patients with malignant melanoma are known to increase the overall risk of second primary cancer [29, 30]. The type of malignancies reported differs depending on the subtype of melanoma. In general, patients with malignant melanomas had increased occurrence of thyroid cancer

(cutaneous melanoma), renal cancer (non-acral, mucosal, and uveal melanomas), and lymphoma (non-acral and acral melanomas). The proposed biological rationale was the common oncogenic mutations of the mitogen-activated protein kinase pathway in cutaneous melanomas and thyroid cancers, the shared immunogenicity and BAP1 aberrations in kidney cancers, cutaneous and uveal melanomas, and the decreased immune surveillance for lymphomas and melanomas [31]. Second, the incidence of adrenal gland neoplasms as a second primary malignancy revealed a high incidence ratio in specific primary sites, including hypopharynx, other endocrine tissue (including the thymus), small intestine, liver, stomach, nodal non-Hodgkin lymphoma, kidney, and renal pelvis, and breast [32]. The available literature about adrenal gland neoplasms as a second primary cancer is limited; its incidence is higher than expected and does not mention the connection with malignant melanoma.

Choroid plexus tumours, sarcomas, early-onset breast cancers, brain cancers, and leukaemias, can typically co-exist with ACC within LFS, caused by known germline *TP53* mutations. Nevertheless, other cancers, such as lung adenocarcinoma, melanoma, gastrointestinal tumours (i.e., colon, pancreas), kidney, thyroid, and gonadal germ cells (i.e., ovarian, testicular, and prostate), may develop along with ACC in patients with less explored germline *TP53* mutations [4, 5, 33–35]. In addition, second malignancies have also been reported in ACC patients without hereditary cancer syndromes [36, 37]. In particular, Ayala-Ramirez et al. reported a frequency of 11.5% of patients with other cancers before or after their diagnosis of ACC. Breast and prostate cancers were the most common (both 18.4%), followed by skin cancer (10.5%), non-small cell lung cancer (10.5%), endometrial carcinoma (7.9%), papillary thyroid cancer (5.2%), renal cell carcinoma (5.2%), and melanoma (5.2%). However, no association or specific tumour pattern has been catalogued in previous studies, and there is no recognised link between ACC and melanoma.

On the other hand, in patients with a history of cancer, suspicious adrenal masses pose the crucial issue of differential diagnosis between adrenal metastasis and ACC [25]. In general, adrenal metastases are the most common malignant lesions affecting the adrenal gland and the second most common adrenocortical tumour after benign adenomas [38]. Almost any cancer can spread to the adrenal glands, but some tumours are more likely than others to metastasize to this region. The cancers that most frequently spread to the adrenal gland(s) are lung cancer, kidney cancer (renal cell carcinoma), and malignant melanoma, followed by breast, colon, and rectal cancer. Furthermore, post-mortem examination of patients with advanced-stage melanoma

has found adrenal gland metastases in approximately 50% of cases, making the adrenal gland the fourth most common site of metastasis after lung, liver, and bone [14]. Therefore, adrenal metastasis would be the most likely diagnosis in a patient with a suspicious adrenal mass and previous history of melanoma. However, according to our case series and our casuistic review, where melanoma co-existed in 2.3% of ACC cases, and adrenal metastasis from melanoma was observed in 0.6% of patients with suspicious adrenal masses, the possibility of primary adrenal cancer should always be considered.

From a molecular perspective, two of our patients had somatic *BRAF* mutations detected at the malignant melanoma level. *BRAF*, serine/threonine kinase, plays a vital role in the RAS-MEK-ERK pathway that relays extracellular signals for cell proliferation and survival. Somatic variants of the *BRAF* gene are associated with 60% of malignant melanomas and moderate to high frequency in colorectal, ovarian, and papillary thyroid carcinomas [39, 40]. *BRAF* mutations have also been described in few cases of ACC. For instance, Kotoula et al. observed *BRAF* variants in two out of 35 ACC samples [41]. Our group also previously detected recurrent somatic alterations in genes not previously associated with ACC, including *BRCA1*, *BRCA2*, and *BRAF*, in 9 out of 117 specimens analysed [20]. However, no *BRAF* variants were detected in ACC samples from the present small case series using targeted sequencing.

Of note, we identified a few somatic alterations in our three ACC samples. In all cases, we detected a somatic mutation in one Wnt/ $\beta$ -catenin related gene, with additional variants in *KMT2D* in Case 2 and *TP53* in Case 3. This finding agrees with previous pan-genomic studies that collectively revealed modification of the Wnt/ $\beta$ -catenin pathway in 41% of ACC cases [17, 19]. Specifically, in Case 1, a well-known, activating missense *CTNNB1* variant has been observed. This likely oncogenic mutation is described in different types of cancer [42–45] and about 30% of ACC [17, 19, 20]. In both other cases, somatic missense mutations in gene *APC*, coding for a tumor suppressor protein that acts as an antagonist of the Wnt/ $\beta$ -catenin signalling pathway, were detected. Furthermore, in Case 2, we observed an additional likely pathogenic, somatic missense mutation in gene *KMT2D*. *KMT2D* is a histone H3 lysine-4 methyltransferase required for FOXA1, PBX, and oestrogen receptor (ER) recruitment and activation. AKT binds and phosphorylates *KMT2D*, attenuating methyltransferase activity and ER function, whereas PI3K- $\alpha$  inhibition enhances *KMT2D* activity. This activity regulates remodelling and organization of

chromatin and can potentially contribute to the blasphemous appearance of the neoplasm. Somatic mutations in these genes have been previously reported in a small percentage of ACC [20]. Finally, in Case 3, we detected a deletion in the well-known tumour-suppressor gene *TP53*. Again, this is following previous studies, where somatic alterations in the p53 apoptosis/Rb1 cell-cycle pathway (i.e., *TP53*, *CDKN2A*, *RB1*, *CDK4*, and *CCNE1*) were altered in 45% of ACCs. Interestingly, this area overlaps with the neoplastic development and progression in metastatic melanoma.

In conclusion, a complete diagnostic workup should be carried out to exclude ACC in patients with rapidly enlarging adrenal masses, even in patients with current or previous history of melanoma. An experienced Adrenal MDT has a crucial role to ensure timely management and adequate monitoring.

According to our interesting findings on a small case series, we believe that a future large and systematic study on the occurrence of adrenal gland neoplasms as second primary cancers after melanoma (or vice versa) is needed.

#### Abbreviations

17OHP	17 Hydroxyprogesterone
ACC	Adrenal Carcinoma
ACTH	Adrenocorticotrophic Hormone
CEDAM	Centre for Endocrinology, Diabetes and Metabolism
CT	Computed Tomography
DHEAS	Dehydroepiandrosterone sulfate
DNA	Deoxyribonucleic Acid
eGFR	Estimated Glomerular Filtration Rate
ENSAT	European Network For The Study of Adrenal Tumours
FDG	Fluorodeoxyglucose
FFPE	Formalin Fixed Paraffin Embedded
HBRC	Human Biomaterial Resource Centre
HNPCC	Hereditary Non-Polyposis Colorectal Cancer
HPF	High Power Field
LFS	Li-Fraumeni Syndrome
MAF	Minor Allele Frequency
MDT	Multi-disciplinary Meeting
NGS	Next Generation Sequencing
NSE	Neurone Specific Enolase
PET	Positron Emission Tomography
SMA	Smooth Muscle Actin
TAP	Thorax Abdomen and Pelvis
TCGA	The Cancer Genome Atlas
VAF	Variant Allele Frequency

#### Supplementary Information

The online version contains supplementary material available at <https://doi.org/10.1186/s12902-022-01253-7>.

**Additional file 1: Table S1.** List of genes included in the customised panel for Next Generation Sequencing.

#### Acknowledgements

This manuscript is in memory of Vaishnavi Kumar.

### Authors' contributions

YLK, VK, YSE and CLR: physicians of the patients Case 1 and Case 2, MA: specialist nurse caring for patients Case 1 and Case 2, OK and BA: physicians of the patient Case 3, JL performed sequencing and bioinformatics analysis for the genetic findings, KS and SDC provided histological evaluation and documentation for Case 1 and Case 2, SK provided histological evaluation and documentation for Case 3, YLK and VK wrote the draft of the manuscript and prepared tables, JL, BA and SDC contributed to manuscript draft and tables, CLR conceptualised the case report, supervised the study and contributed to write the manuscript. All co-authors reviewed the manuscript and provided feedback. The authors read and approved the final manuscript.

### Funding

This work was partially supported by the Deutsche Krebshilfe Stiftung (project number 70112969 to CLR). The funding body played no role in any part of the design of the study, data collection and interpretation or manuscript writing.

### Availability of data and materials

The DNA sequencing dataset generated and/or analysed during the current study are available in the BioProject repository at the link <http://www.ncbi.nlm.nih.gov/bioproject/910169> (BioProject ID PRJNA910169). The other datasets are available from the corresponding author on reasonable request.

### Declarations

#### Ethics approval and consent to participate

All patients provided written informed consent for data collection and use of biomaterial including genetic analysis. Both participating Institutions obtained local ethical approval (Birmingham Human Resource Centre HBRC 11–660, Wuerzburg 88/11). Research was carried out in compliance with the Helsinki Declaration (<https://www.wma.net/policies-post/wma-declaration-of-helsinki-ethical-principles-for-medical-research-involving-human-subjects/>).

#### Consent for publication

all patients provided written consent for publication. A copy of the consent form is available for the Editor to review upon request.

#### Competing interests

The Authors declare that no financial or non-financial conflict of interest could be perceived as prejudicing the impartiality of the research reported.

Received: 19 May 2022 Accepted: 15 December 2022

Published online: 06 January 2023

### References

- Else T, Kim AC, Sabolch A, Raymond VM, Kandathil A, Cacioli EM, et al. Adrenocortical carcinoma. *Endocr Rev*. 2014;35(2):282–326.
- Libe R. Adrenocortical carcinoma (ACC): diagnosis, prognosis, and treatment. *Front Cell Dev Biol*. 2015;3:45.
- Mai PL, Malkin D, Garber JE, Schiffman JD, Weitzel JN, Strong LC, et al. Li-Fraumeni syndrome: report of a clinical research workshop and creation of a research consortium. *Cancer Gene Ther*. 2012;205(10):479–87.
- Bougeard G, Renaux-Petel M, Flaman JM, Charbonnier C, Fermey P, Belotti M, et al. Revisiting Li-Fraumeni syndrome from TP53 mutation carriers. *J Clin Oncol*. 2015;33(21):2345–52.
- Mai PL, Best AF, Peters JA, DeCastro RM, Khincha PP, Loud JT, et al. Risks of first and subsequent cancers among TP53 mutation carriers in the National Cancer Institute Li-Fraumeni syndrome cohort. *Cancer*. 2016;122(23):3673–81.
- Lodish M. Genetics of adrenocortical development and Tumors. *Endocrinol Metab Clin N Am*. 2017;46(2):419–33.
- Raymond VM, Everett JN, Furtado LV, Gustafson SL, Jungbluth CR, Gruber SB, et al. Adrenocortical carcinoma is a lynch syndrome-associated cancer. *J Clin Oncol*. 2013;31(24):3012–8.
- Bertherat J. Adrenocortical cancer in carney complex: a paradigm of endocrine tumor progression or an association of genetic predisposing factors? *J Clin Endocrinol Metab*. 2012;97(2):387–90.
- Menon RK, Ferrau F, Kurzwinski TR, Rumsby G, Freeman A, Amin Z, et al. Adrenal cancer in neurofibromatosis type 1: case report and DNA analysis. *Endocrinol Diabetes Metab Case Rep*. 2014;2014:140074.
- He Y, Xu L, Li Q, Feng M, Wang W. Synchronous adrenocortical carcinoma and ovarian malignant mixed germ cell tumor: a case report and literature review. *Medicine (Baltimore)*. 2018;97(20):e10730.
- Inoue T, Terai A, Terachi T, Souma T, Yoshida O. Synchronous testicular seminoma and adrenocortical carcinoma: a case report. *Int J Urol*. 1998;5(6):615–7.
- Khayat CM, Johnston DL. Rhabdomyosarcoma, osteosarcoma, and adrenocortical carcinoma in a child with a germline p53 mutation. *Pediatr Blood Cancer*. 2004;43(6):683–6.
- Kovacs Z, Jung I, Bara T, Bara TJ, Azamfirei L, Kovacs Z, et al. First case report of a sporadic adrenocortical carcinoma with gastric metastasis and a synchronous gastrointestinal stromal tumor of the stomach. *Medicine (Baltimore)*. 2015;94(37):e1549.
- Borges FC, Ramos C, Ramos A, Mendes GP, Murteira R, Soares P, et al. Monitoring real-life utilization of pembrolizumab in advanced melanoma using the Portuguese National Cancer Registry. *Pharmacoepidemiol Drug Saf*. 2021;30(3):342–9.
- Ascierto PA, Kirkwood JM, Grob JJ, Simeone E, Grimaldi AM, Maio M, et al. The role of BRAF V600 mutation in melanoma. *J Transl Med*. 2012;10:85.
- Akbani R, Ng PK, Werner HM, Shahmoradgol M, Zhang F, Ju Z, et al. Corrigendum: a pan-cancer proteomic perspective on the Cancer genome atlas. *Nat Commun*. 2015;6:4852.
- Assie G, Letouze E, Fassnacht M, Jouinot A, Luscip W, Barreau O, et al. Integrated genomic characterization of adrenocortical carcinoma. *Nat Genet*. 2014;46(6):607–12.
- Juhlin CC, Goh G, Healy JM, Fonseca AL, Scholl UI, Stenman A, et al. Whole-exome sequencing characterizes the landscape of somatic mutations and copy number alterations in adrenocortical carcinoma. *J Clin Endocrinol Metab*. 2015;100(3):E493–502.
- Zheng S, Cherniack AD, Dewal N, Moffitt RA, Danilova L, Murray BA, et al. Comprehensive Pan-genomic characterization of adrenocortical carcinoma. *Cancer Cell*. 2016;29(5):723–36.
- Lippert J, Appenzeller S, Liang R, Sbiera S, Kircher S, Altieri B, et al. Targeted molecular analysis in adrenocortical carcinomas: a strategy towards improved personalized prognostication. *J Clin Endocrinol Metab*. 2018.
- Heaton JH, Wood MA, Kim AC, Lima LO, Barlas FM, Almeida MQ, et al. Progression to adrenocortical tumorigenesis in mice and humans through insulin-like growth factor 2 and beta-catenin. *Am J Pathol*. 2012;181(3):1017–33.
- Altieri B, Colao A, Faggiano A. The role of insulin-like growth factor system in the adrenocortical tumors. *Minerva Endocrinol*. 2019;44(1):43–57.
- Crona J, Beuschlein F. Adrenocortical carcinoma - towards genomics guided clinical care. *Nat Rev Endocrinol*. 2019;15(9):548–60.
- Pittaway JFH, Guasti L. Pathobiology and genetics of adrenocortical carcinoma. *J Mol Endocrinol*. 2019;62(2):R105–R19.
- Fassnacht MDO, Else T, Baudin E, Berruti A, de Krijger RR, Haak HR, et al. European Society of Endocrinology Clinical Practice Guidelines on the Management of Adrenocortical Carcinoma in adults, in collaboration with the European network for the study of adrenal Tumors. *Eur J Endocrinol*. 2018;179(4):G1–G46.
- Kimpel O, Bedrose S, Megerle F, Berruti A, Terzolo M, Kroiss M, et al. Adjuvant platinum-based chemotherapy in radically resected adrenocortical carcinoma: a cohort study. *Br J Cancer*. 2021;125(9):1233–8.
- Fassnacht M, Terzolo M, Allolio B, Baudin E, Haak H, Berruti A, et al. Combination chemotherapy in advanced adrenocortical carcinoma. *N Engl J Med*. 2012;366(23):2189–97.
- Henning JEK, Deutschbein T, Altieri B, Steinhauer S, Kircher S, Sbiera S, et al. Gemcitabine-based chemotherapy in adrenocortical carcinoma: a Multicenter study of efficacy and predictive factors. *J Clin Endocrinol Metab*. 2017;102(11):4323–32.

29. Bradford PT, Freedman DM, Goldstein AM, Tucker MA. Increased risk of second primary cancers after a diagnosis of melanoma. *Arch Dermatol*. 2010;146(3):265–72.
30. Deng W, Wang Y, Liu X, Liu J, Wang L, Yang Z, et al. Assessment of trends in second primary cancers in patients with metastatic melanoma from 2005 to 2016. *JAMA Netw Open*. 2020;3(12):e2028627.
31. Loya A, Gombos DS, Patel SP. Second primary malignancies in patients with melanoma subtypes: analysis of 120,299 patients from the SEER database (2000–2016). *Front Oncol*. 2022;12:853076.
32. Rashed WM, Saad AM, Al-Husseini MJ, Galal AM, Ismael AM, Al-Tayeb AM, et al. Incidence of adrenal gland tumor as a second primary malignancy: SEER-based study. *Endocr Connect*. 2018;7(10):1040–8.
33. Qian M, Cao X, Devidas M, Yang W, Cheng C, Dai Y, et al. TP53 germline variations influence the predisposition and prognosis of B-cell acute lymphoblastic Leukemia in children. *J Clin Oncol*. 2018;36(6):591–9.
34. Guha T, Malkin D. Inherited TP53 mutations and the Li-Fraumeni syndrome. *Cold Spring Harb Perspect Med*. 2017;7:4.
35. Valdez JM, Nichols KE, Kesserwan C. Li-Fraumeni syndrome: a paradigm for the understanding of hereditary cancer predisposition. *Br J Haematol*. 2017;176(4):539–52.
36. Ayala-Ramirez M, Jasim S, Feng L, Ejaz S, Deniz F, Busaidy N, et al. Adrenocortical carcinoma: clinical outcomes and prognosis of 330 patients at a tertiary care center. *Eur J Endocrinol*. 2013;169(6):891–9.
37. Venkatesh S, Hickey RC, Sellin RV, Fernandez JF, Samaan NA. Adrenal cortical carcinoma. *Cancer*. 1989;64(3):765–9.
38. Cingam SR, Mukkamalla SKR, Karanchi H. Adrenal Metastasis. *Treasure Island (FL): StatPearls*; 2022.
39. Rajagopalan H, Bardelli A, Lengauer C, Kinzler KW, Vogelstein B, Velculescu VE. Tumorigenesis: RAF/RAS oncogenes and mismatch-repair status. *Nature*. 2002;418(6901):934.
40. Brose MS, Volpe P, Feldman M, Kumar M, Rishi I, Guerrero R, et al. BRAF and RAS mutations in human lung cancer and melanoma. *Cancer Res*. 2002;62(23):6997–7000.
41. Kotoula V, Sozopoulos E, Litsiou H, Fanourakis G, Koletsis T, Voutsinas G, et al. Mutational analysis of the BRAF, RAS and EGFR genes in human adrenocortical carcinomas. *Endocr Relat Cancer*. 2009;16(2):565–72.
42. Gao C, Wang Y, Broadus R, Sun L, Xue F, Zhang W. Exon 3 mutations of CTNNB1 drive tumorigenesis: a review. *Oncotarget*. 2018;9(4):5492–508.
43. White BD, Chien AJ, Dawson DW. Dysregulation of Wnt/beta-catenin signaling in gastrointestinal cancers. *Gastroenterology*. 2012;142(2):219–32.
44. Robinson DR, Zylstra CR, Williams BO. Wnt signaling and prostate cancer. *Curr Drug Targets*. 2008;9(7):571–80.
45. Mukherjee N, Bhattacharya N, Alam N, Roy A, Roychoudhury S, Panda CK. Subtype-specific alterations of the Wnt signaling pathway in breast cancer: clinical and prognostic significance. *Cancer Sci*. 2012;103(2):210–20.

## Publisher's Note

Springer Nature remains neutral with regard to jurisdictional claims in published maps and institutional affiliations.

**Ready to submit your research? Choose BMC and benefit from:**

- fast, convenient online submission
- thorough peer review by experienced researchers in your field
- rapid publication on acceptance
- support for research data, including large and complex data types
- gold Open Access which fosters wider collaboration and increased citations
- maximum visibility for your research: over 100M website views per year

**At BMC, research is always in progress.**

Learn more [biomedcentral.com/submissions](https://biomedcentral.com/submissions)

